

# Current Concepts in the Diagnosis and Treatment of Diabetic Retinopathy

October 18, 2006

Douglas Mehr, MD  
Rocky Mountain Retina Consultants  
Salt Lake City, Utah

## Epidemiology

18 million adults in United States  
30% undiagnosed  
WHO: 4% 1995 to 5.4% in 2025  
Developed countries: 6.0% to 7.6%  
24,000 become legally blind each year  
5,000 cases of blindness

## Epidemiology

DR leading cause of legal blindness in adults: 8% of cases  
Over age 50: visual impairment  
23.5% diabetics  
Increased risk of glaucoma and cataracts

## Cost to Society

\$132 billion 2002 to \$156 billion 2010  
\$192 billion in 2020  
Diabetics spend >2.5x healthcare dollars  
1997: \$10,071 vs. \$2669 per patient  
\$13,243 per capita 2002

## Epidemiology

Diabetic retinopathy affects 50%  
More than 5 million have DR  
700,000 cases PDR annually  
26% with DM for 25-50 years develop PDR  
Type I greater risk than Type II

### Impact on Patient

Unable to drive or read  
Loss of employment/disability  
Loss of independence  
Depression

Loss of lower extremities, dialysis, MI,  
stroke, early death (leaving spouse and  
children)

### Risk Factors

Obesity  
Family history (genetic predisposition)  
Smoking  
Pregnancy

### Systemic Problems

Diabetic retinopathy affects 50%

Peripheral neuropathy (40%)  
Diabetic nephropathy (35%)  
Cardiovascular disease (43%)  
Hypertension (22% in Type I and 58% in Type II)  
Stroke  
Gastrointestinal complaints

Asymmetric disease

Think carotid occlusive disease or vein occlusion.

### Incidence of Diabetic Retinopathy

Duration of IDDM	Incidence of Retinopathy
5-7 years	50%
17-35 years	90%

### Guidelines for Examinations

Age of onset of diabetes	First examination	Follow-up examinations
<30 years	5 yrs after diagnosis	Yearly
>30 years	At time of diagnosis	Yearly
Prior to pregnancy	Prior to conception or in the early first trimester.	Every 3 months

### Differential Diagnosis

Hypertensive Retinopathy  
Collagen vascular disease  
HIV/AIDS  
Cardiac embolic disease  
Sickle-cell retinopathy  
Radiation retinopathy  
Vasculitis  
Leukemia  
Hepatitis

How Do We Approach  
the Diabetic Patient?

What questions do we ask?

How do we address questions  
the patient has?

What do we look for on examination?

How Do We Approach  
the Diabetic Patient?

How is your vision?

Has your vision changed? In what way?

Is it bad enough to warrant intervention, i.e.  
cataract surgery, needle in eye, PPV, etc.?

How Do We Approach  
the Diabetic Patient?

Do you take insulin?

What were your blood sugars this morning?  
Yesterday? Average?

How Do We Approach  
the Diabetic Patient?

Do you take insulin?  
Needed for diagnosis code and prognosis.

What were your blood sugars this morning?  
Yesterday? Average?

How Do We Approach  
the Diabetic Patient?

Do you take insulin?  
Needed for diagnosis code and prognosis.

What were your blood sugars this morning?  
Yesterday? Average?  
Are they keeping tight control? Are they even  
monitoring? Do they need to see their internist?

How Do We Approach  
the Diabetic Patient?

What is your current HgA1C?

What is your blood pressure?

### How Do We Approach the Diabetic Patient?

What is your current HgA1C?

If the patient even knows what you're talking about,  
it's great news.

What is your blood pressure?

### How Do We Approach the Diabetic Patient?

What is your current HgA1C?

If the patient even knows what you're talking about,  
it's great news.

What is your blood pressure?

Very important for macular edema.

### Clinical Exam

Cornea: can I properly see the macula to  
assess and treat?

Iris: is there neovascularization?

Angle: gonioscopy for NVA.

Lens: is there a cataract present?

Vitreous: is there hemorrhage?

### Clinical Exam

Optic nerve: NV? How many clock-hours?

Vessels: NVE, IRMA, venous-beading

Macula: exudates, IRH, MA, edema, CWS

Periphery: NVE? room for PRP?

### Signs and Symptoms

Generalized Blurry Vision

Cataract

Macular edema

Preretinal fibrosis

Tractional retinal detachment

Floaters/Curtains/Blobs

Vitreous Hemorrhage

Combined rhegmatogenous-tractional retinal  
detachment

### How Do We Approach the Diabetic Patient?

Make certain the patient understands that  
therapy is aimed at preserving the vision  
that remains.

Treatment goal: **STABILIZATION**

Bad retinopathy = poorer outcomes

## How Do We Approach the Diabetic Patient?

If we do nothing, you will likely lose vision.

You MAY get vision back.

There are side effects from therapy but we are hoping to save central vision.

## How Do We Approach the Diabetic Patient?

Photocoagulation:

- pain during and after procedure
- spots in vision
- loss of peripheral vision
- night blindness
- corneal abrasions/iris burns
- bleeding

## How Do We Approach the Diabetic Patient?

Kenalog:

- FLOATERS
- cataract
- glaucoma
- endophthalmitis

## How Do We Approach the Diabetic Patient?

Vitrectomy:

- pain and swelling
- bleeding
- high IOP
- cataract
- retinal detachment
- endophthalmitis

## Pathogenesis



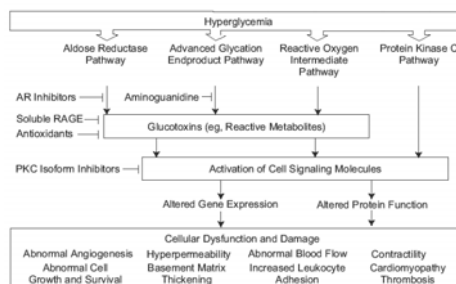

QuickTime™ and a  
TIFF (Uncompressed) decompressor  
are needed to see this picture.

### Pathogenesis

Hyperglycemia leads to cell wall dysfunction

- vascular permeability
- large proteins in extracellular matrix
- oncotic forces
- retinal edema and loss of vision

### Pathogenesis

Subretinal exudates → fibrosis

Ischemia → permanent loss of vision

Vascular endothelial growth factor (VEGF) → neovascularization



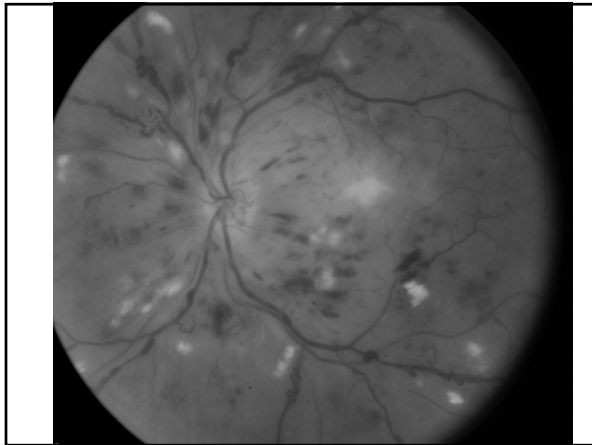

### Pathogenesis

Continued cycle of new vessel growth and regression.

Fibrous tissue accompanies vascular growth.

Partial PVD and contraction of fibrous tissue pulls new vessels to cause VH.

PVD spreads and cannot release causing TRD and macular drag.

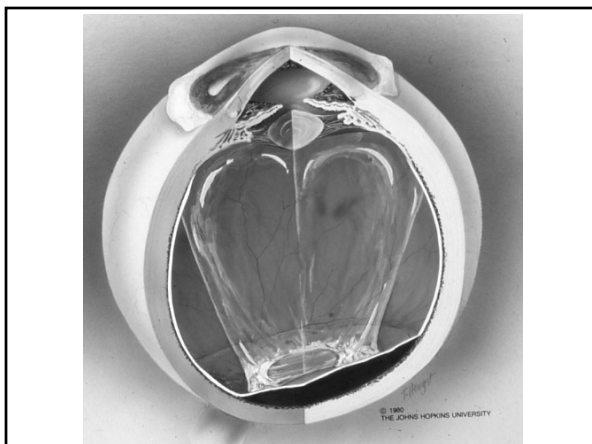

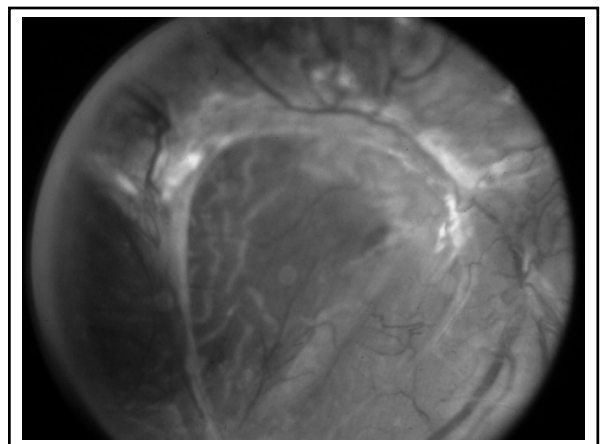

### Pathogenesis

#### Neovascularization

→ vitreous hemorrhage and tractional retinal detachments

→ neovascular glaucoma → blind painful eye → enucleation



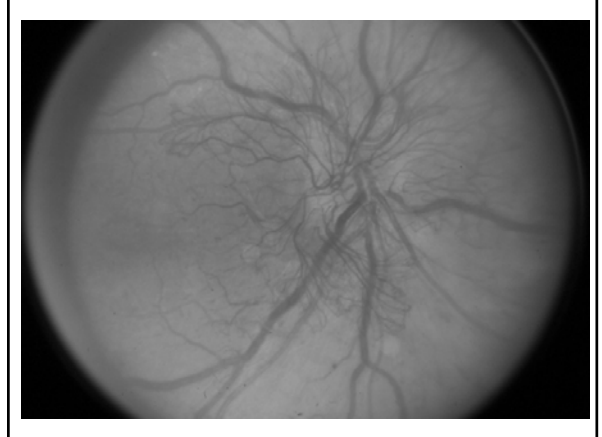

QuickTime™ and a  
TIFF (Uncompressed) decompressor  
are needed to see this picture.

### Stages of Diabetic Retinopathy

No evidence of retinopathy

Mild non-proliferative diabetic  
retinopathy (NPDR)

Moderate NPDR

Severe/Very Severe NPDR

Proliferative diabetic retinopathy (PDR)

### Stages of Diabetic Retinopathy

No evidence of retinopathy

Follow-up in one year

### Stages of Diabetic Retinopathy

Mild non-proliferative diabetic retinopathy (NPDR)

Occasional microaneurysms

Follow-up in 12 months

### Stages of Diabetic Retinopathy

Moderate NPDR

More microaneurysms and scattered hard exudates or cotton-wool spots.

Follow-up in 6-12 months.

### Stages of Diabetic Retinopathy

Severe/Very Severe NPDR      4:2:1 rule

Four quadrants of severe retinal hemorrhages

Two quadrants of venous beading

One quadrant of moderately severe IRMA

(2 present = very severe)

### Stages of Diabetic Retinopathy

Severe/Very Severe NPDR      4:2:1 rule

Follow-up 3-4 months

### Stages of Diabetic Retinopathy

Proliferative diabetic retinopathy (PDR)

Need to decide if panretinal photocoagulation is necessary.

### Stages of Diabetic Retinopathy

High-risk characteristics (from DRS):

1. NVD, at least one-third of disc.
2. NVD on or within one disc diameter of the disc and vitreous or preretinal hemorrhage.
3. NVE, at least half of disc area and vitreous or preretinal hemorrhage.

## Stages of Diabetic Retinopathy

High-risk characteristics (from DRS):

If present, proceed with PRP.

May initiate sooner for other concerns.



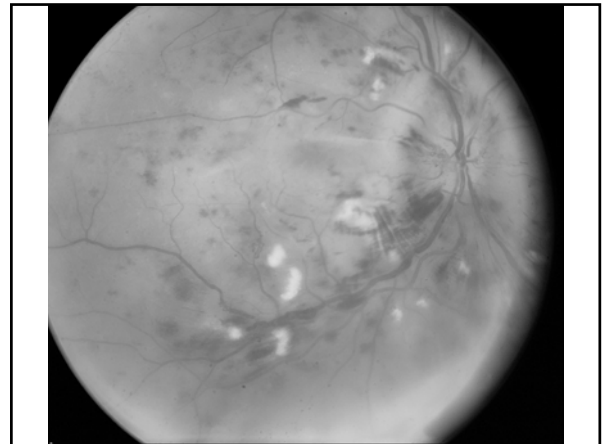

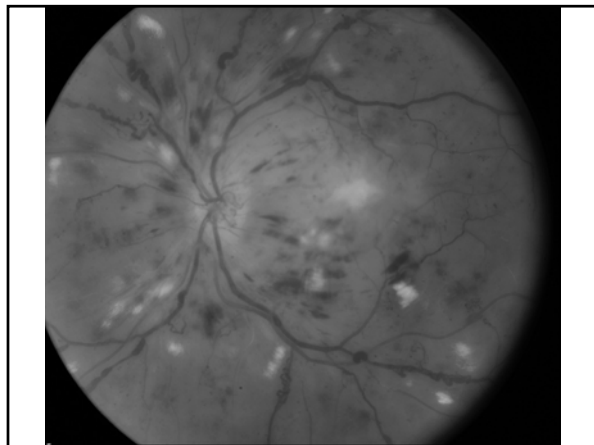

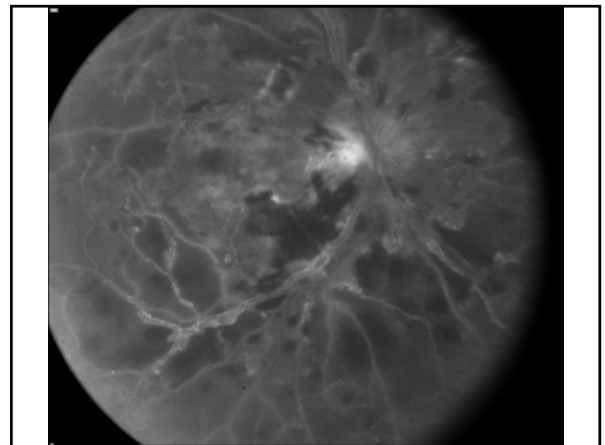

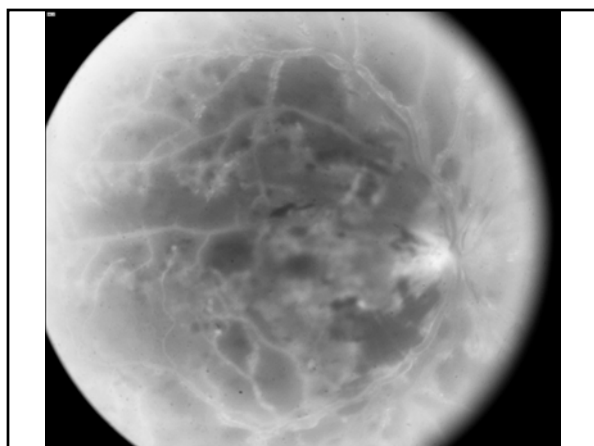

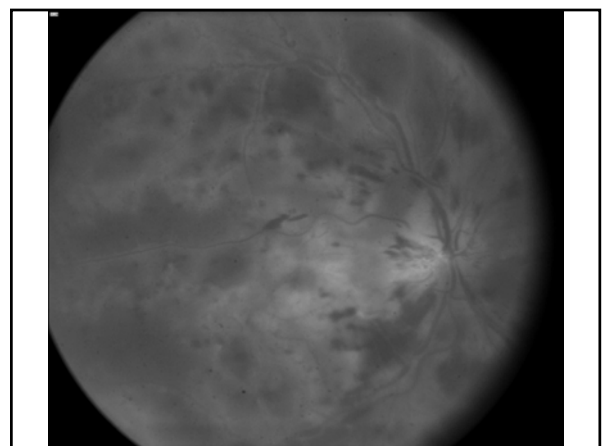

### Laser Photocoagulation

Where to treat?  
What kind of lens?  
What wavelength?  
Method of delivery (SL, LIO, OR)?  
How often do we treat?

Not just a matter of “throw some laser in.”

### Macular Edema

When is it clinically significant?

1. Thickening at or within 500 microns of FAZ.
2. Hard exudates at or within 500 microns of FAZ with associated thickening of adjacent retina.
3. A zone of retinal thickening one disc area or larger, any part of which is within one disc diameter of the center of the macula.

### Laser Photocoagulation

Where to treat?  
What kind of lens?  
What wavelength?  
Method of delivery (SL, LIO, OR)?  
How often do we treat?

Not just a matter of “throw some laser in.”



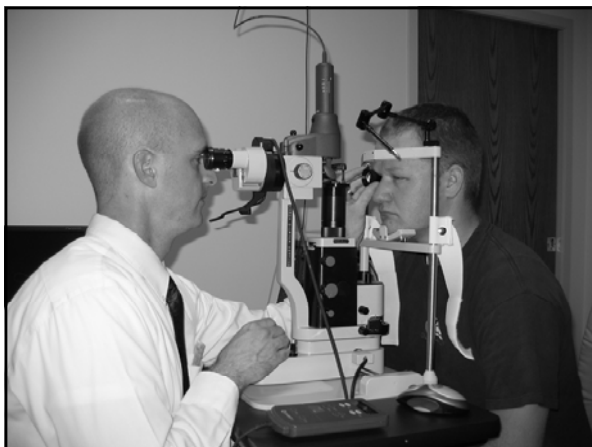

### Ancillary Testing

Fluorescein angiogram  
Optical Coherence Tomography (OCT)  
Ultrasound  
Fundus photos

Blood glucose  
HgA1C  
Blood pressure



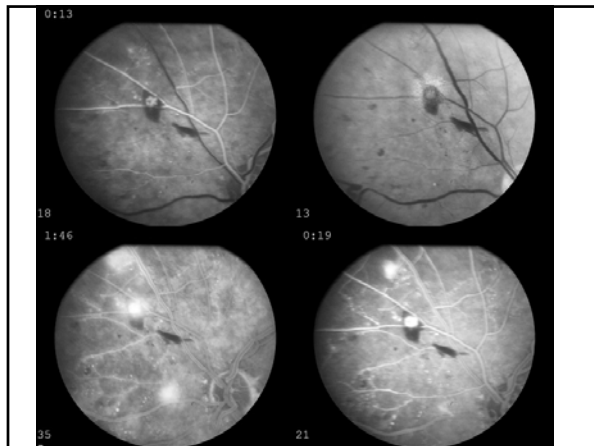

## Ancillary Testing

Fluorescein angiogram  
Optical Coherence Tomography (OCT)  
Ultrasound  
Fundus photos

Blood glucose  
HgA1C  
Blood pressure



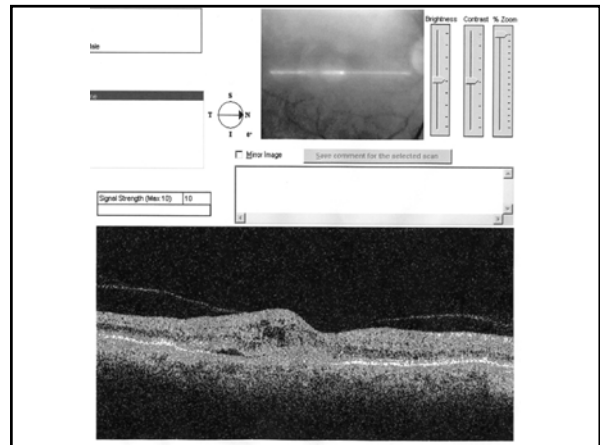

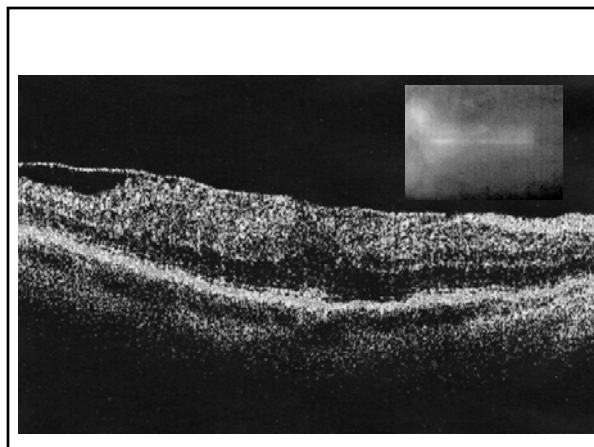

## Ancillary Testing

Fluorescein angiogram  
Optical Coherence Tomography (OCT)  
Ultrasound  
Fundus photos

Blood glucose  
HgA1C  
Blood pressure



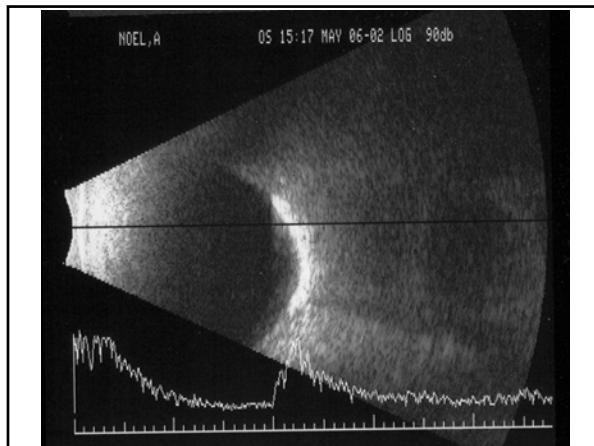

### Ancillary Testing

Fluorescein angiogram  
Optical Coherence Tomography (OCT)  
Ultrasound  
Fundus photos

Blood glucose  
HgA1C  
Blood pressure



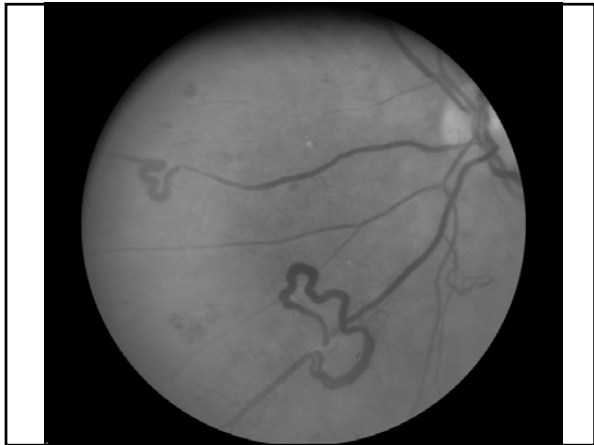

Images taken 8 weeks apart.

Diabetic retinopathy evolves over a short period of time



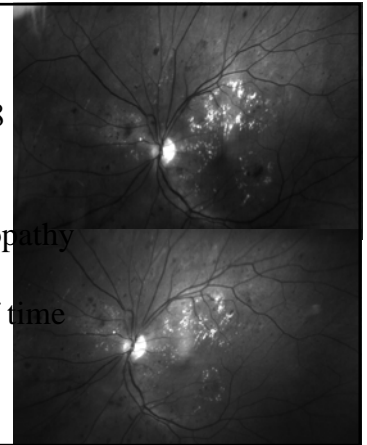

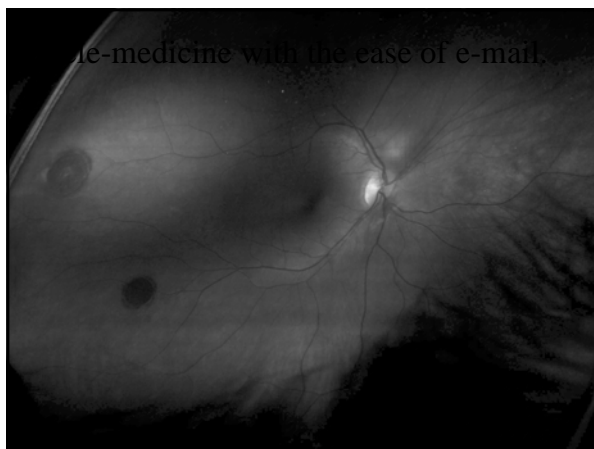

### Medical Management

Intensive blood glucose control:  
Oral medications  
Insulin

Anti-hypertensives

## Ocular Management

Eye examinations

Laser

Intravitreal Kenalog (steroid)

Cataract surgery

Vitrectomy

Glaucoma filtering surgery



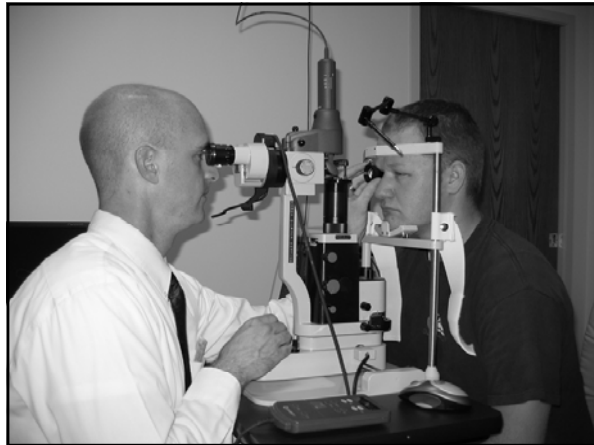

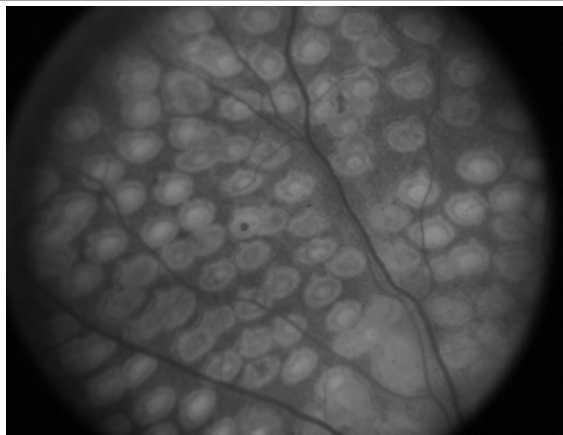

## Ocular Management

Eye examinations

Laser

Intravitreal Kenalog (steroid)

Cataract surgery

Vitrectomy

Glaucoma filtering surgery

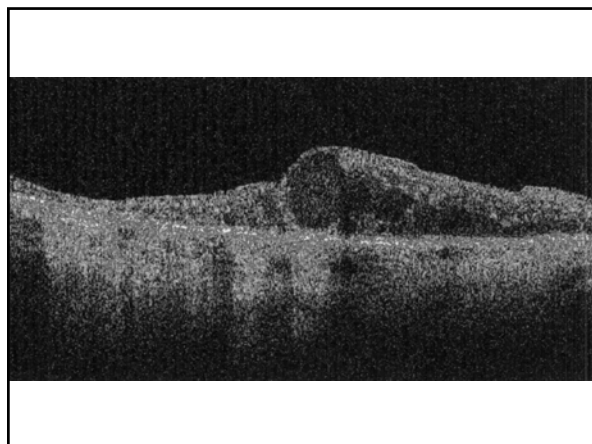

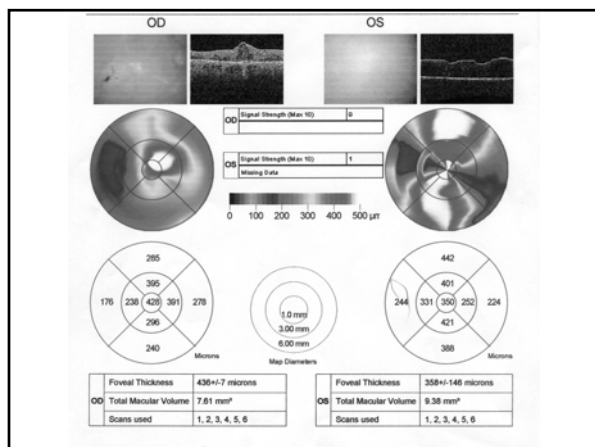

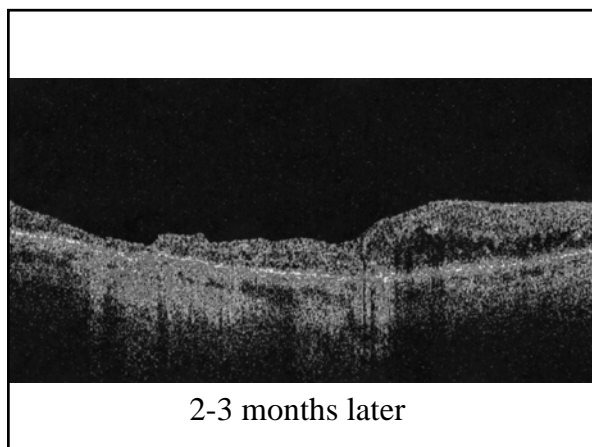

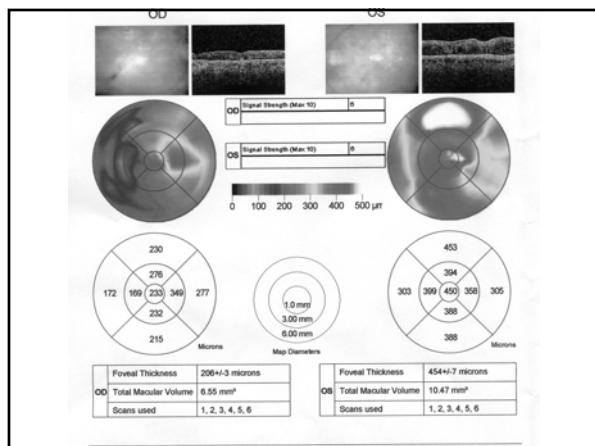

Ocular Management

- Eye examinations
- Laser
- Intravitreal Kenalog (steroid)
- Cataract surgery
- Vitrectomy
- Glaucoma filtering surgery



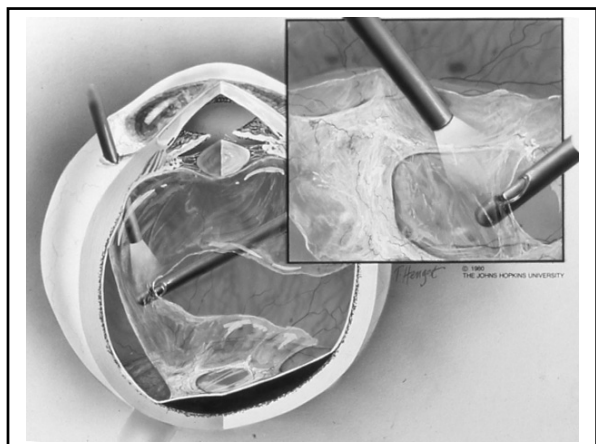

# Video 20g Vitrectomy



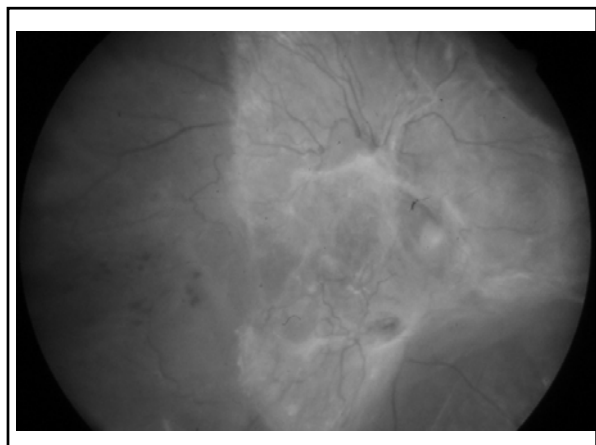

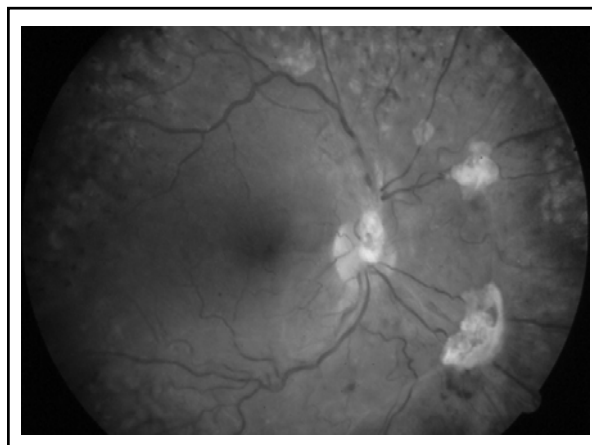

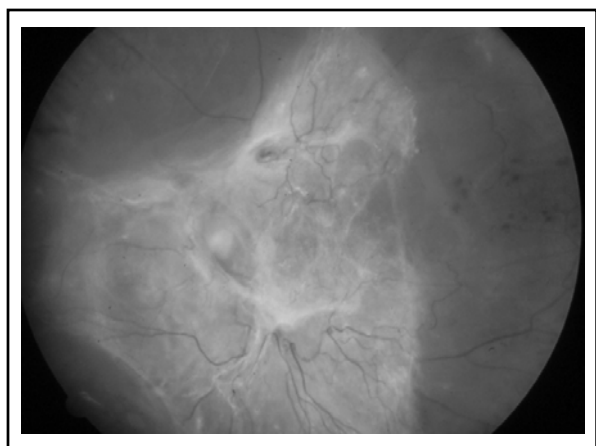

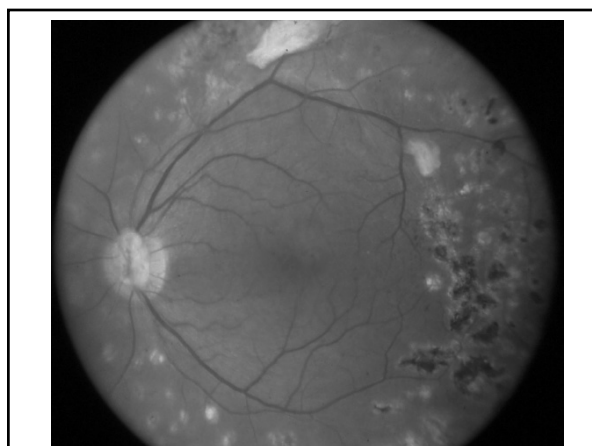

### Studies

Pituitary Ablation Studies  
Diabetic Retinopathy Study  
Diabetic Retinopathy Vitrectomy Study  
Early Treatment Diabetic Retinopathy Study  
Diabetes Control and Complication Trial  
United Kingdom Prospective Diabetes Study  
DRCR

### Diabetic Retinopathy Study (DRS)

Is xenon arc and argon laser photocoagulation effective for severe nonproliferative diabetic retinopathy (NPDR) and PDR?

20/100 or better with severe NPDR in both eyes or PDR (active) in one eye.

Randomized to laser or indefinite deferral.

### Diabetic Retinopathy Study (DRS)

Is xenon arc and argon laser photocoagulation effective for severe nonproliferative diabetic retinopathy (NPDR) and PDR?

50% reduction in severe vision loss (5/200) over 5 years.

### Diabetic Retinopathy Study (DRS)

Four high-risk characteristics (HRCs) identified:

1. Presence of VH or preretinal hemorrhage
2. Presence of neovascularization
3. Presence of neovascularization on or within one disc diameter of disc.
4. Moderate or severe NVD (NVD >  $\frac{1}{3}$  of disc area or NVE >  $\frac{1}{2}$  disc area).

### Diabetic Retinopathy Study (DRS)

3 or more HRCs = PRP

2 or less HRCs = still benefit from PRP, but 2-year risk of severe visual loss without treatment was so small that risk of treatment outweigh benefit.

Argon safer than xenon arc.

### Diabetic Retinopathy Vitrectomy Study (DRVS)

Is early vitrectomy preferable to deferral when vitreous hemorrhage or very severe PDR is present?

Entry: Recent VH reducing acuity to 5/200 or less for at least one month.

Randomized: PPV 1-6 months or at 12 months



### Diabetic Retinopathy Vitreectomy Study (DRVS)

Is early vitrectomy preferable to deferral when vitreous hemorrhage or very severe PDR is present?

Early vitrectomy improves outcomes.

Caveat: Studied over 20 years ago. We now have improved surgical techniques.

### Diabetic Retinopathy Vitreectomy Study (DRVS)

Better visual outcomes.

Better anatomic results.

Long-term benefit most apparent with Type I.

Advantage increases with increasing severity.

### Early Treatment Diabetic Retinopathy Study (ETDRS)

Evaluated photocoagulation and aspirin treatment patients with NPDR and early PDR.

### Early Treatment Diabetic Retinopathy Study (ETDRS)

Thickening at or within 500 microns of FAZ.

Hard exudates at or within 500 microns of FAZ with associated thickening of adjacent retina.

A zone of retinal thickening one disc area or larger, any part of which is within one disc diameter of the center of the macula.

### Early Treatment Diabetic Retinopathy Study (ETDRS)

Immediate or delayed focal laser.

Immediate or delayed scatter laser.

ASA 650 mg/day

### Early Treatment Diabetic Retinopathy Study (ETDRS)

CSME = prompt focal argon laser = reduced likelihood of vision loss and increased likelihood of vision gain

Edema not CSME = observation

Focal before scatter (PRP)

Early Treatment Diabetic  
Retinopathy Study (ETDRS)

Aspirin did not help or hurt and did not  
increase risk of VH

Diabetes Control and Complication Trial

Will intensive control of blood glucose slow  
development of diabetic retinopathy? Will it  
slow progression?

Diabetes Control and Complication Trial

Will intensive control of blood glucose slow  
development of diabetic retinopathy? Will it  
slow progression?

76% reduction in development  
54% reduction in progression

U.K. Prospective Diabetes Study

For Type II DM will intensive blood glucose  
management reduce microvascular  
complications including retinopathy  
progression?

Will intensive blood pressure control reduce  
microvascular complications including  
retinopathy progression?

U.K. Prospective Diabetes Study

For Type II DM will intensive blood glucose  
management reduce microvascular  
complications including retinopathy  
progression? Yes.

Will intensive blood pressure control reduce  
microvascular complications including  
retinopathy progression? Yes.

Diabetic Retinopathy Clinical  
Research Network (DRCR.net)

Laser vs. peribulbar triamcinolone for edema

Laser vs. intravitreal triamcinolone for  
macular edema

Utility of vitrectomy for diabetic macular  
edema.

## Emerging Therapies

Vitrectomy for CSME

PKC inhibitors

Anti-VEGF (Macugen, Lucentis)

Sustained-release steroid implants  
(Retisert)



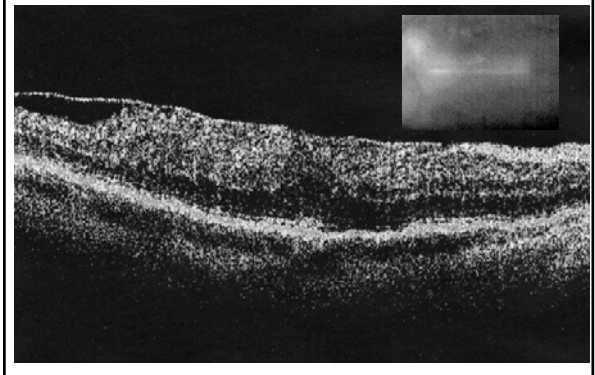

## Emerging Therapies

PKC inhibitors: oral agents

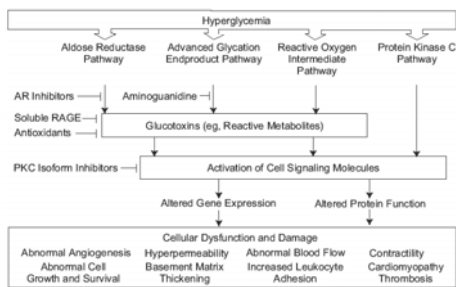

## Emerging Therapies

Anti-VEGF (Macugen, Lucentis)

Aptamers bind to VEGF leading to regression of NV and edema.

Avastin used off-label currently.  
Safe and cost-effective.





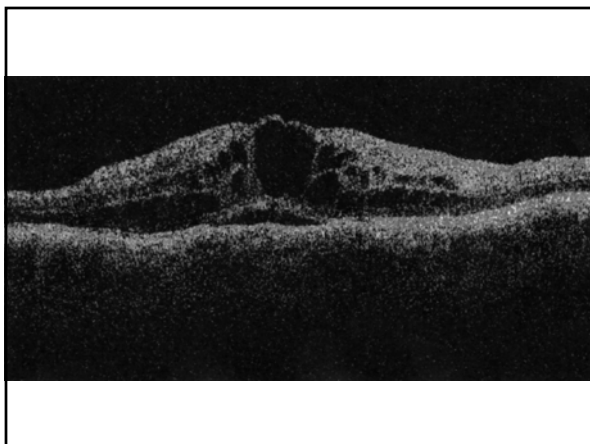

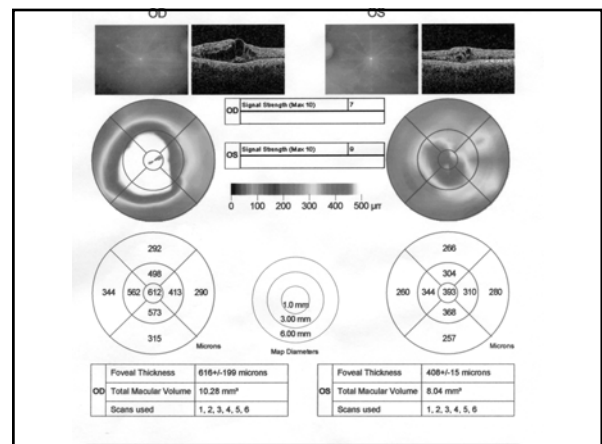

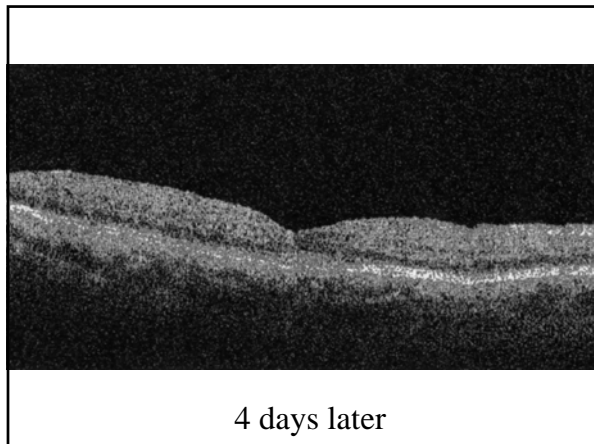

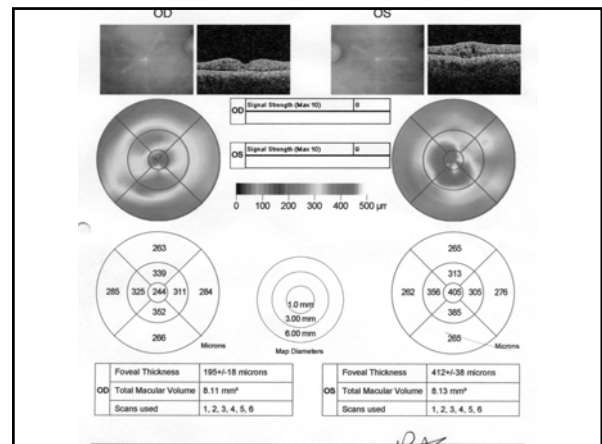

### Emerging Therapies

Sustained-release steroid implants (Retisert) available for uveitis.

\$18,000 (orphan drug)

Guarantee of cataract formation

33% develop glaucoma

### Emerging Therapies

Improved surgical techniques and instrumentation = less pain and faster recovery.

25 g Video

