

DIABETIC RETINOPATHY UPDATE: 2008

Diabetes Telehealth Series
December 17, 2008
Michael P. Teske, MD

DIABETES AND EYE DISEASE: LEARNING OBJECTIVES

- Identify systemic risk factors
- Differentiate clinical stages
- Describe treatment strategies & screening guidelines
- Recognize importance of team approach

2

DIABETES MELLITUS: EPIDEMIOLOGY

- 135 million people with diabetes worldwide (90% type 2)
- 300 million people with diabetes projected by 2025

3

DIABETES MELLITUS: EPIDEMIOLOGY

- 16 million Americans affected
- 800,000 new cases/year (type 2)
- 2x greater risk: African Americans, Latinos, Native Americans

4

DIABETIC RETINOPATHY

- Retinal complications of diabetes
- Leading cause of blindness in working-age Americans

5

Primary care physician

+

Ophthalmologist

↓

Systemic control,
timely screening,
early Rx

6



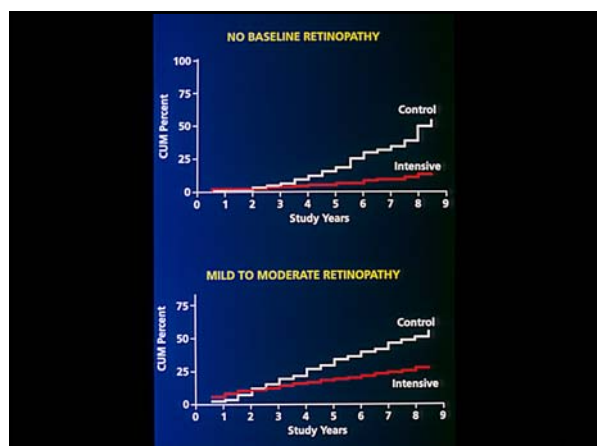

INTENSIVE GLUCOSE CONTROL: NO BASELINE RETINOPATHY

- 76% reduction in risk of developing progressive retinopathy

8

INTENSIVE GLUCOSE CONTROL: MILD TO MODERATE RETINOPATHY

- 54% reduction in progression of retinopathy
- 47% reduction in development of severe NPDR or PDR
- 59% reduction in need for laser surgery

9

UKPDS: TYPE 2 DIABETES

- Increased glucose & BP control decreases progression of retinopathy

10

UKPDS: RESULTS

- Hemoglobin A_{1c} reduced from 7.9 to 7.0 = 25% decrease in microvascular complications
- BP reduced to <150/85 mm Hg = 34% decrease in retinopathy progression

11

HYPERTENSION CONTROL

- As important as glucose control in lowering risk of diabetic retinopathy
- ACE inhibitor or beta blocker decreases microvascular complications

12

DCCT/UKPDS LESSONS

- Professional & patient education
- Good glucose & BP control
- Regular examination

13

ADDITIONAL SYSTEMIC CONTROLS

- Decreasing proteinuria with ACE inhibitors may improve macular edema

14

Lowering cholesterol may lead to decreased hard exudates & improved vision.

15

DIABETIC RETINOPATHY & CARDIOVASCULAR DISEASE

- PDR a risk indicator for MI, stroke, amputation
- PDR elevates risk of developing nephropathy

16

DIABETIC RETINOPATHY: PATHOGENESIS

Increased glucose
↓
VEGF
↓
Capillary permeability/
vasoproliferation

17



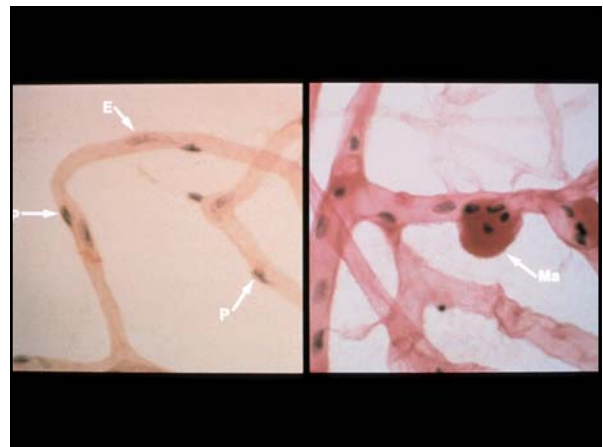

DIABETIC RETINOPATHY: CLINICAL STAGES

- Nonproliferative diabetic retinopathy (NPDR)
- Preproliferative diabetic retinopathy
- Proliferative diabetic retinopathy (PDR)

19

NPDR: EARLY CLINICAL SIGNS

- Microaneurysms
- Hard exudates
- Intraretinal hemorrhages

Patients may be asymptomatic.

20



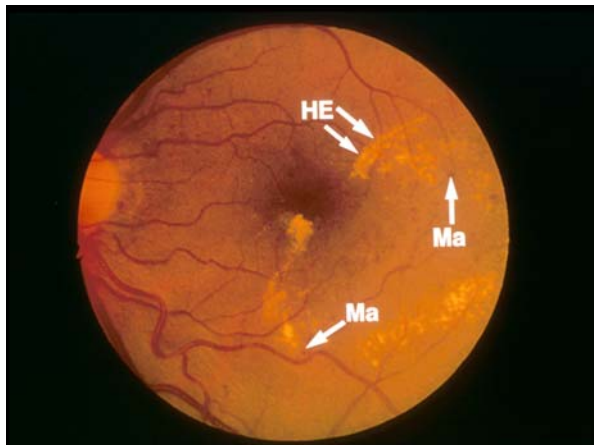

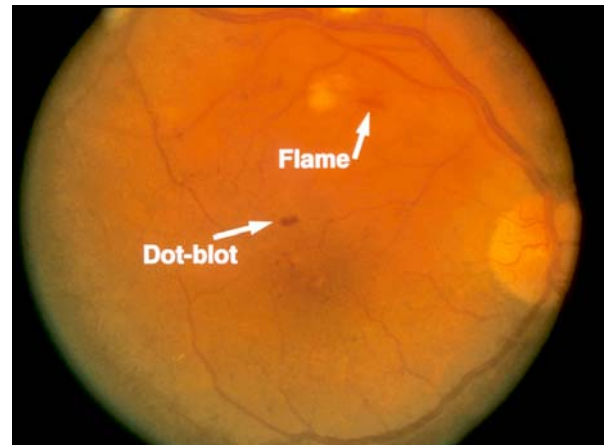

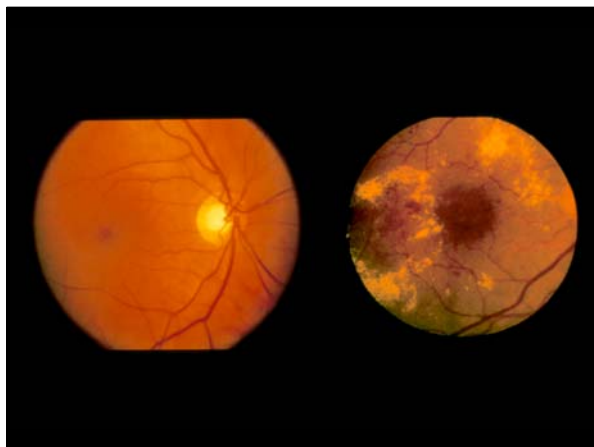

DIABETIC MACULAR EDEMA

- Diabetes ≤ 5 yrs = 5% prevalence
- Diabetes ≥ 15 yrs = 15% prevalence

24



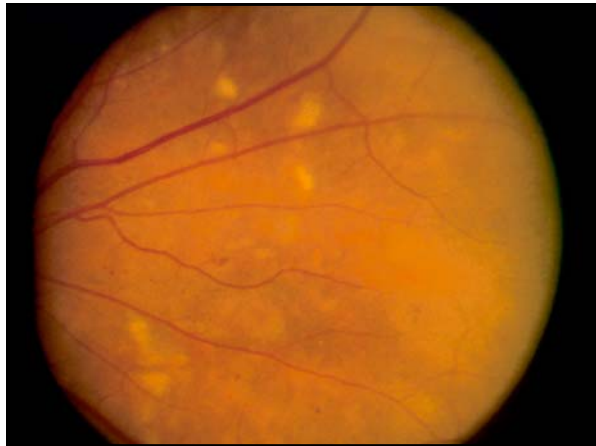

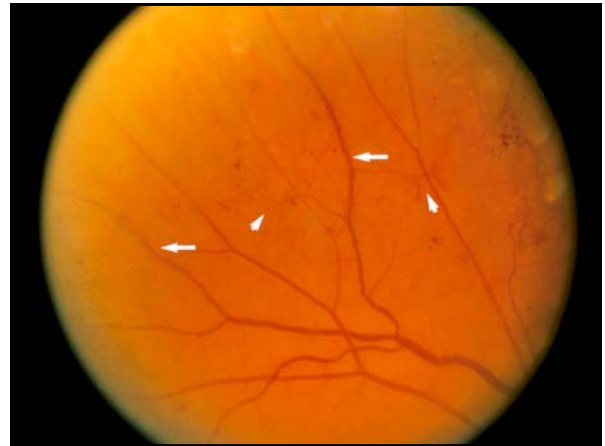

PDR: CLINICAL SIGNS

- Neovascularization
- Vitreous hemorrhage & traction
- NPDR features, including macular edema

27

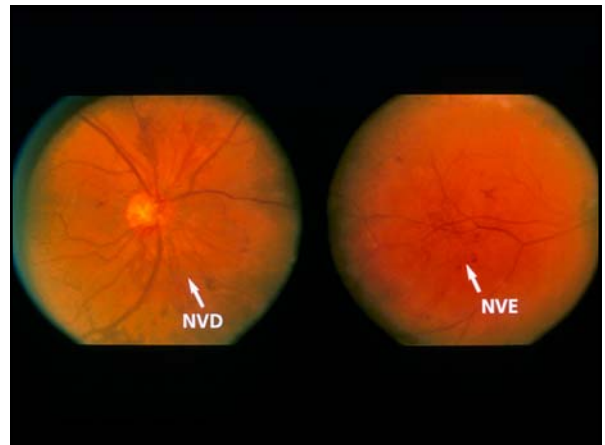

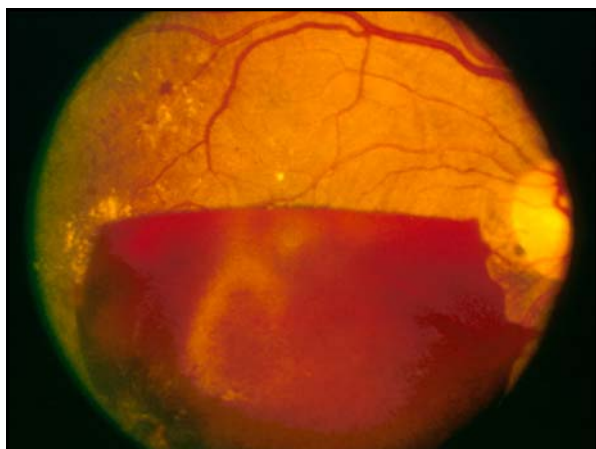

VITREOUS HEMORRHAGE: SYMPTOMS

- Floaters
- Severe visual loss

Requires immediate
ophthalmologic consultation

30



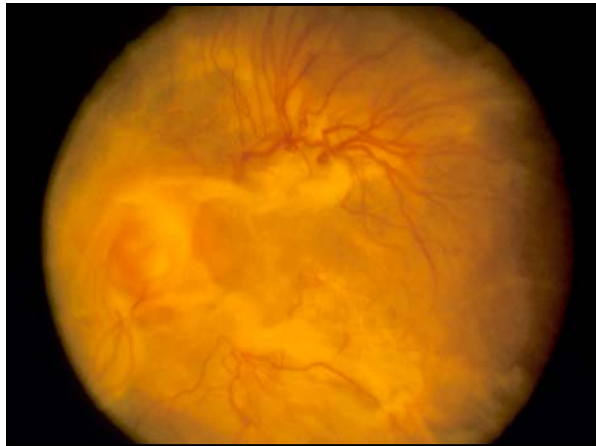

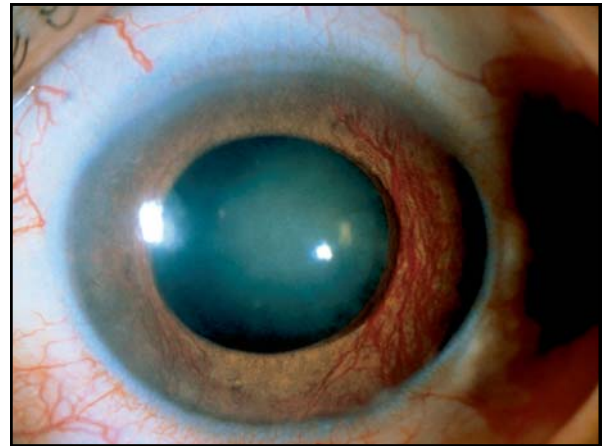

INSULIN USERS Dx <AGE 30

Duration (yrs)	PDR Prevalence
5	negligible
15	25%
20	55%

33

INSULIN USERS Dx >AGE 30

Duration (yrs)	PDR Prevalence
20 yrs	20%

PDR less common among non-insulin users

34

REVIEW OF CLINICAL STAGES

- Nonproliferative diabetic retinopathy
 - Patients may be asymptomatic
- Preproliferative retinopathy
 - Laser therapy at this stage may help prevent long-term visual loss
- Proliferative retinopathy
 - Major cause of severe visual loss

35

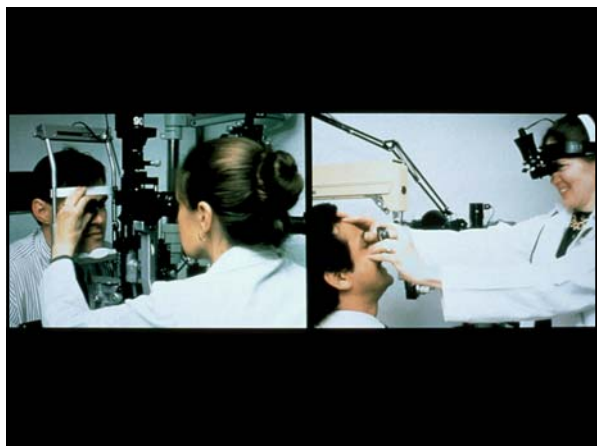

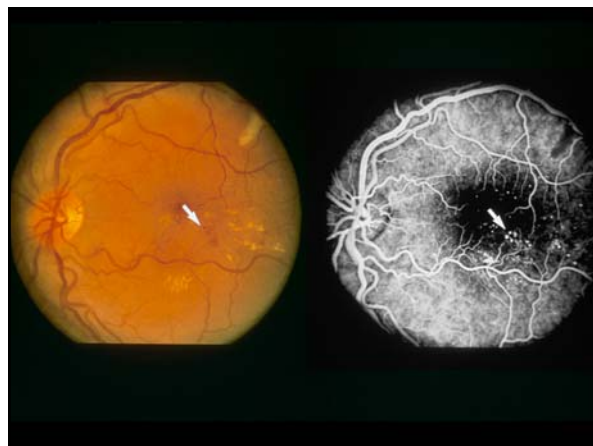

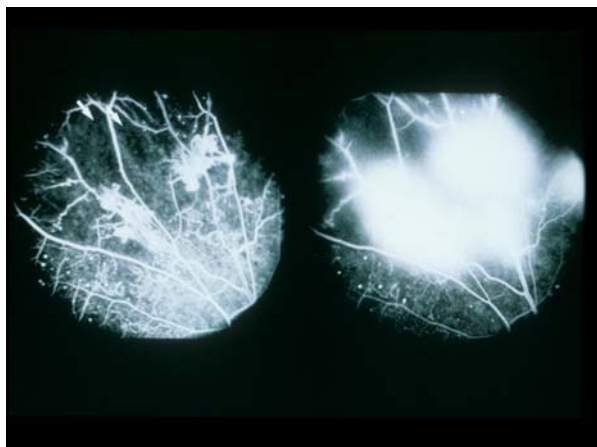

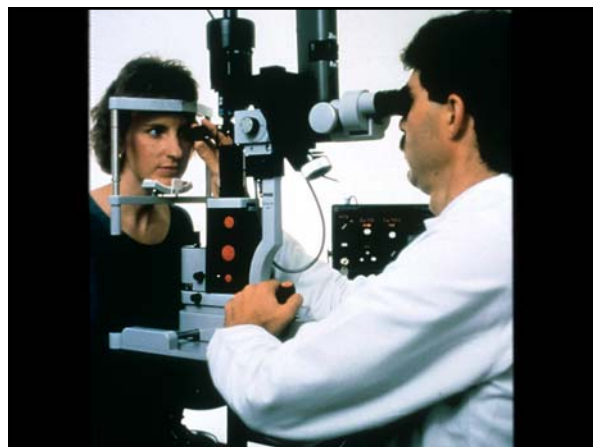

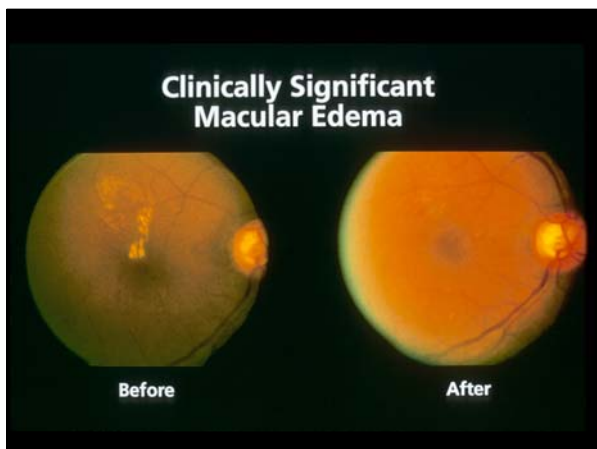

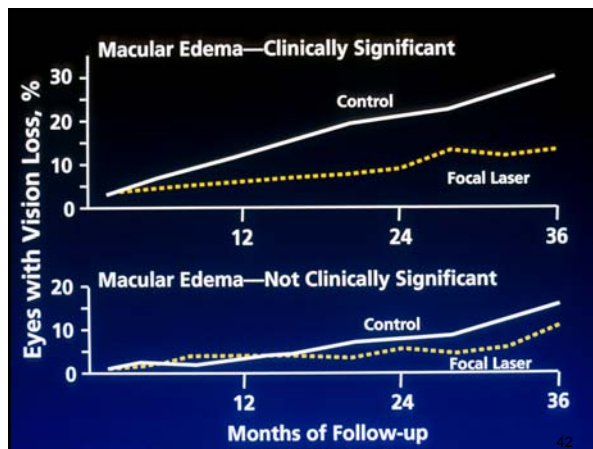

PANRETINAL PHOTOCOAGULATION (PRP)

- Outpatient procedure
- Approx. 1000 to 2000 burns
- 1 to 3 sessions

43



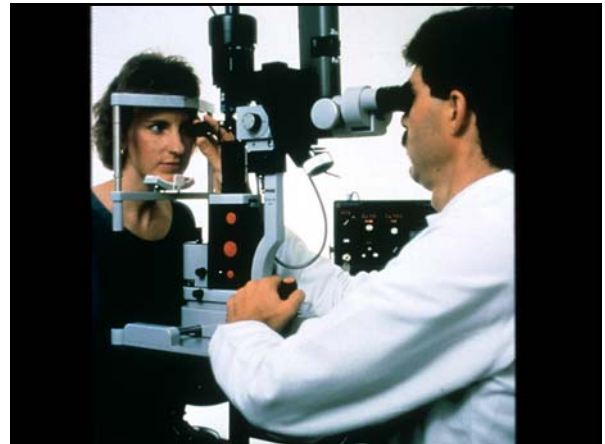

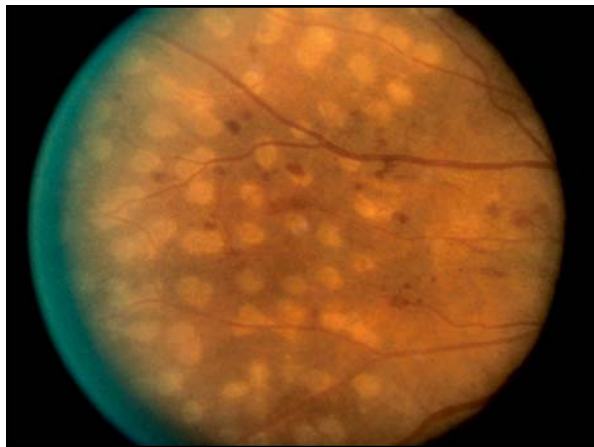

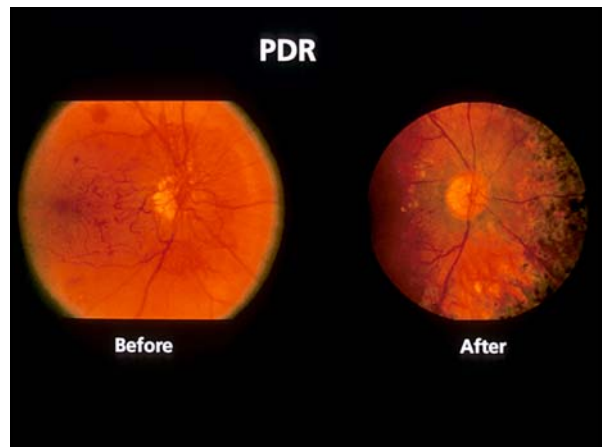

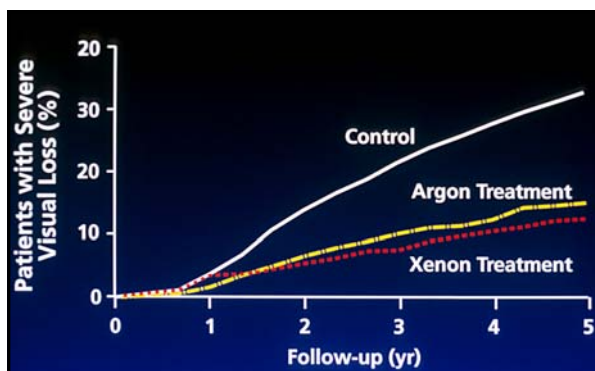

(Adapted with permission from Ferris FL, Davis MD, and Aiello LM: Drug therapy: treatment of diabetic retinopathy. *New Eng J Med* 1999;341(9):667-678. Copyright © 1999, Massachusetts Medical Society. All rights reserved.)

47

PRP: SIDE EFFECTS

- Decreased night vision
- Decreased peripheral vision

48

VITRECTOMY

- Remove vitreous hemorrhage
- Repair retinal detachment
- Allow treatment with PRP

49



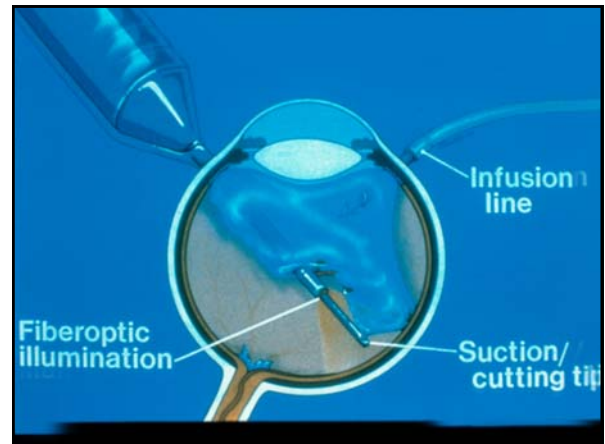

Vitrectomy



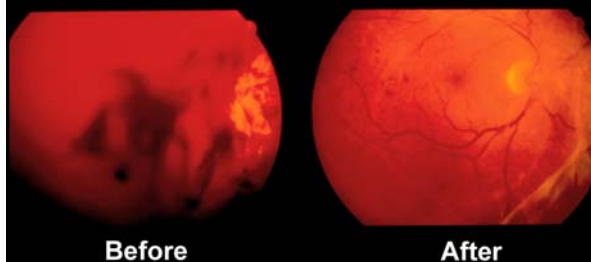

Before

After

TREATMENT OPTIONS: REVIEW

- Laser photocoagulation surgery
 - Focal macular laser for CSME
 - Panretinal photocoagulation for PDR
- Vitrectomy
 - May be necessary for vitreous hemorrhage or retinal detachment

52

Emerging Treatments in Diabetic Retinopathy

- Intravitreal steroids
- Anti-VEGF agents
- New drug delivery systems

53

SCREENING GUIDELINES: PATIENTS WITH TYPE 1 DIABETES

- Annual ophthalmologic exams starting 5 years after diagnosis & not before puberty

54

PATIENTS WITH TYPE 2 DIABETES

- Annual ophthalmologic exams starting at time of Dx

55

DIABETES & PREGNANCY

- Ophthalmologic exam before conception
- Ophthalmologic exam during first trimester
- Follow-up depends on baseline grade

56

ACCESS & COMPLIANCE

- 36% missed annual ocular exam
- 60% missed laser surgery

57

GOALS FOR SUCCESS

- Better systemic control of:
 - Hemoglobin A_{1c}
 - BP
 - Kidney status
 - Serum lipids

58

GOALS FOR SUCCESS

- Timely screening reduces risk of blindness from 50% to 5%
- 100% screening estimated to save \$167 million annually

59

NEED FOR IMPROVED SCREENING

- Treatment for DR may be 90% effective in preventing severe vision loss (VA <5/200)
- However, the number of patients with diabetes referred by primary care providers for ophthalmic care is far below the guidelines of the ADA and AAO
- 25,000 cases of diabetes-related blindness occur in US each year

60

U.S. DIABETES CENTER

- 18 million Americans affected
- New case diagnosed every 40 seconds
- Average life expectancy 15 years less than non-diabetic population
- Diabetes kills 1 American every 3 minutes
- 75% will die of heart disease or stroke

61

PREVALENCE OF DIABETIC RETINOPATHY AMONG ADULTS

- Approximately 4.1 million US adults 40 years and older have diabetic retinopathy
- Among adults with DM, estimated 40% have retinopathy and 8% have vision-threatening retinopathy

62

RISK FACTORS FOR DIABETIC RETINOPATHY

- Duration of diabetes
- Severity of hyperglycemia
- Hypertension
- Retinopathy can accelerate during puberty and pregnancy

63